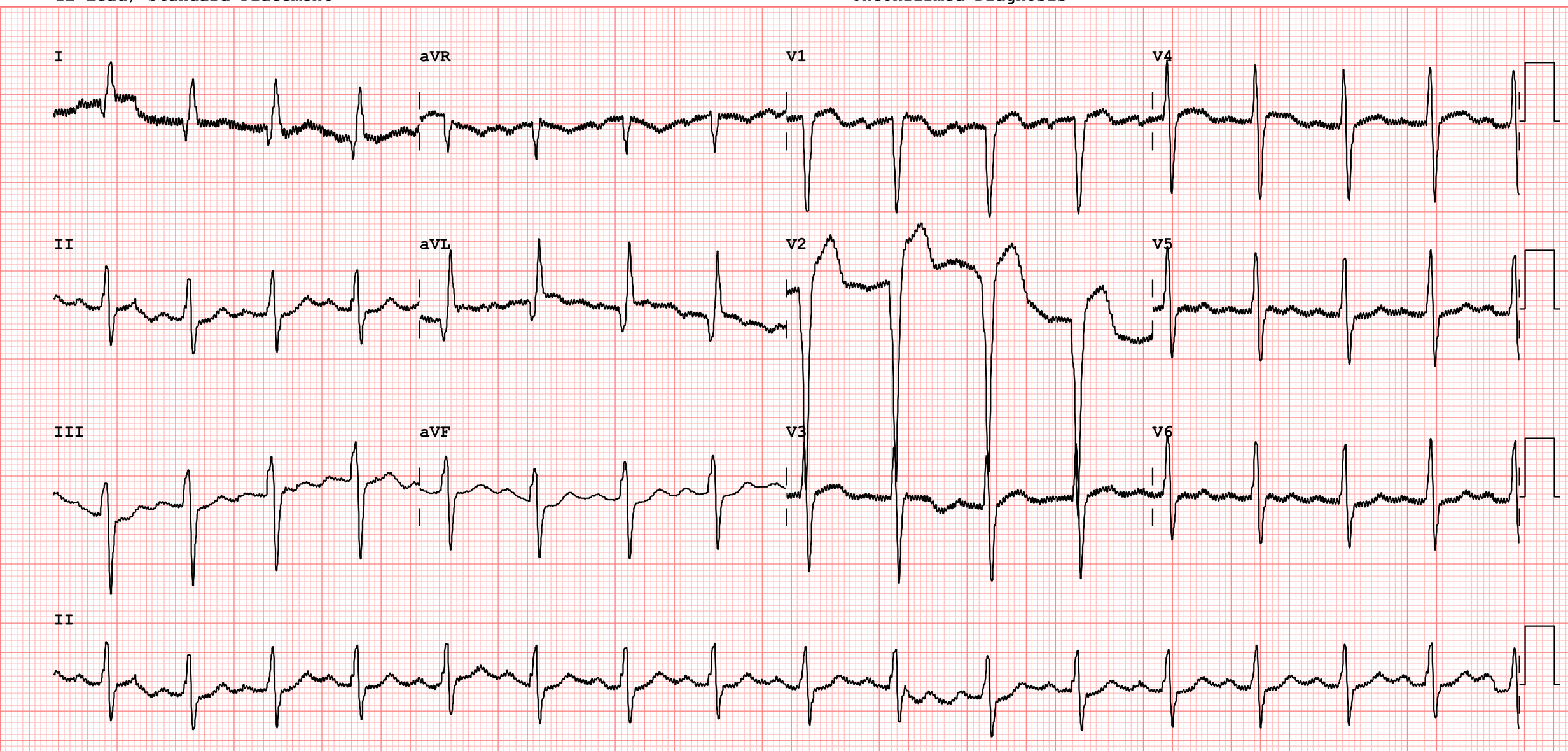
RUDHARAPU DEVENDER 29/12/2022 09:56:57

38 Years Male SRINIVASA HEART CENTRE,HNK,WGL.

Rate	100	. SINUS OR ECTOPIC ATRIAL TACHYCARDIA.....P axis (-45,135), rate> 99
RR	600	. BORDERLINE LEFT AXIS DEVIATION.....QRS axis (-15,-29)
PR	196	. PROBABLE ANTEROSEPTAL INFARCT, RECENT.....Q, ST>0.15mV, T neg, V1-V2
QRSD	111	. LATERAL LEADS ARE ALSO INVOLVED.....lat Q or ST-T abnormalities
QT	363	. BASELINE WANDER IN LEAD(S) V1,V2
QTcB	469	
QTcF	430	
--AXIS--		
P	169	
QRS	-21	
T	68	

- ABNORMAL ECG -

12 Lead; Standard Placement Unconfirmed Diagnosis



Device: Speed: 25 mm/sec Limb: 10 mm/mV Chest: 10.0 mm/mV F 60~ 0.15-150 Hz 100B CL P?